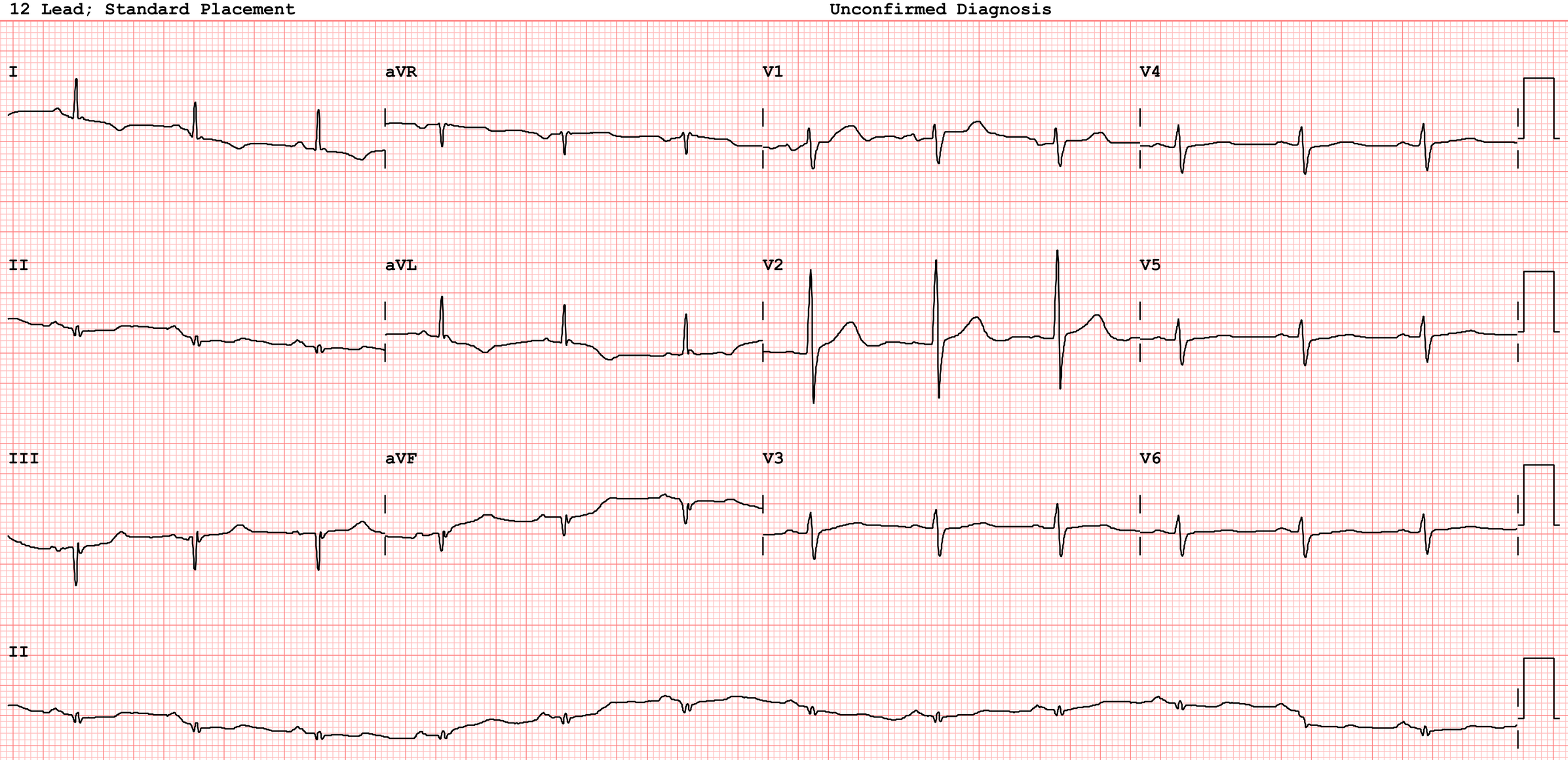
CHOUTURI BABURAO 15/07/2024 10:19:05

73 Years Male SRINIVASA HEART CENTRE,HNK,WGL.

Rate	74	. SINUS RHYTHM	normal P axis, V-rate 50- 99
RR	811	. ABNORMAL R-WAVE PROGRESSION, EARLY TRANSITION	QRS area>0 in V2
PR	148	. INFERIOR INFARCT, OLD	Q >35mS, II III aVF
QRSD	96	. LATERAL LEADS ARE ALSO INVOLVED	lat Q or ST-T abnormalities
QT	389	. BASELINE WANDER IN LEAD(S) V1,V6	
QTcB	432		
QTcF	417		
--AXIS--			
P	31		
QRS	-41		
T	129		

- ABNORMAL ECG -

12 Lead; Standard Placement Unconfirmed Diagnosis



Device: Speed: 25 mm/sec Limb: 10 mm/mV Chest: 10.0 mm/mV F 60~ 0.15-150 Hz 100B CL P?